# Mesial temporal lobe epilepsy with hippocampal sclerosis

**A PRS percentile rank distribution**



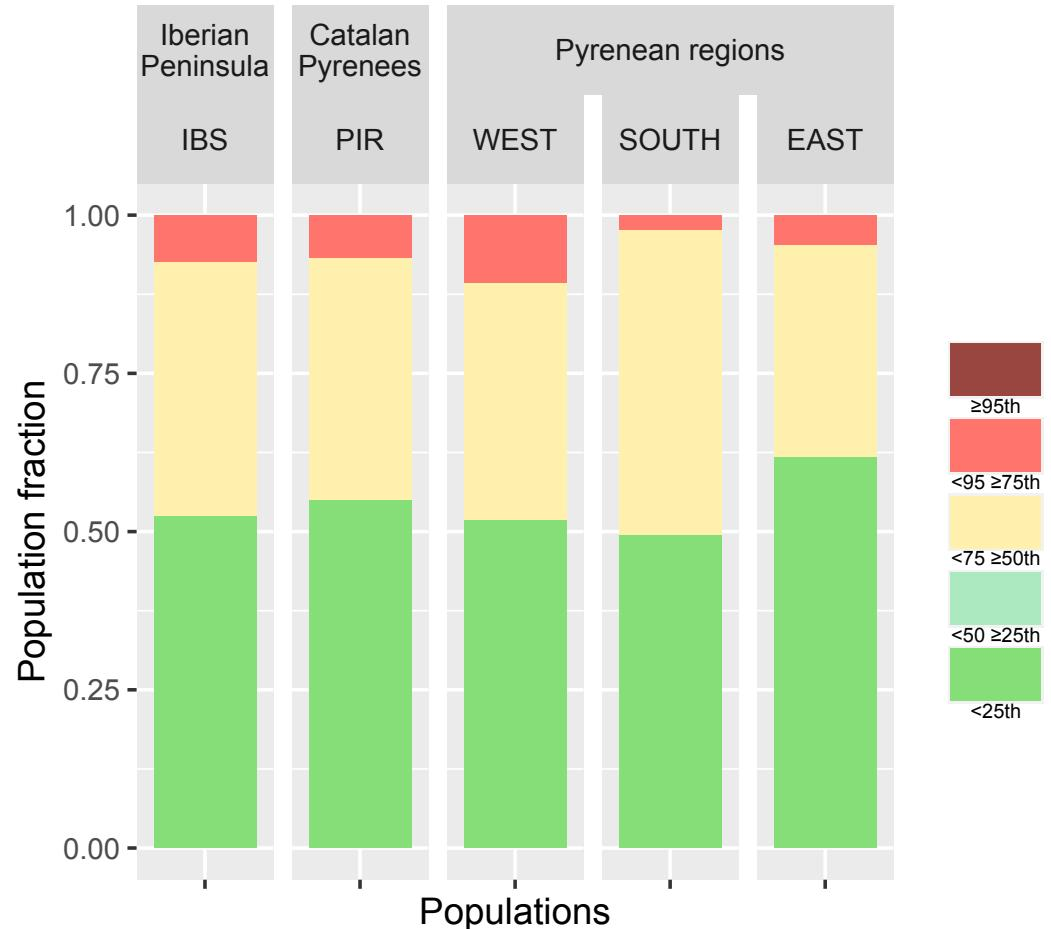

**B PRS distribution**



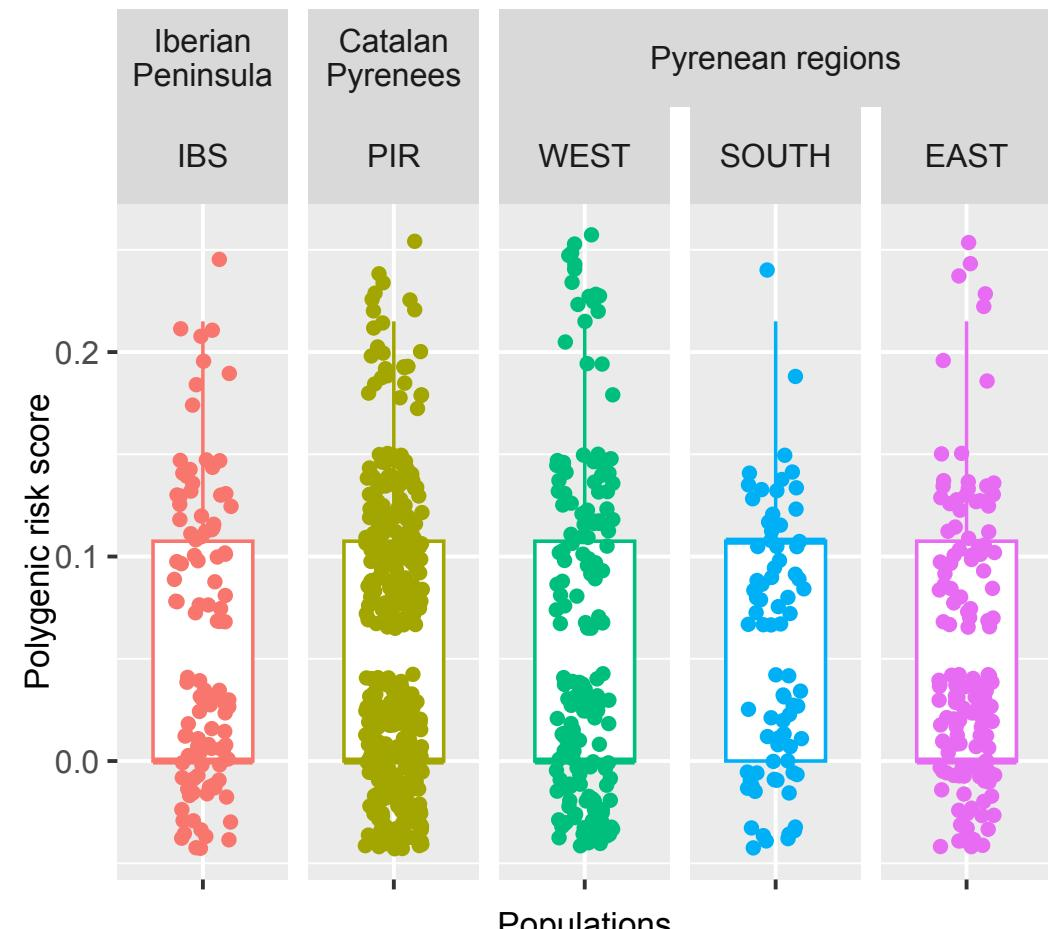

**C Adjusted standardized residuals**



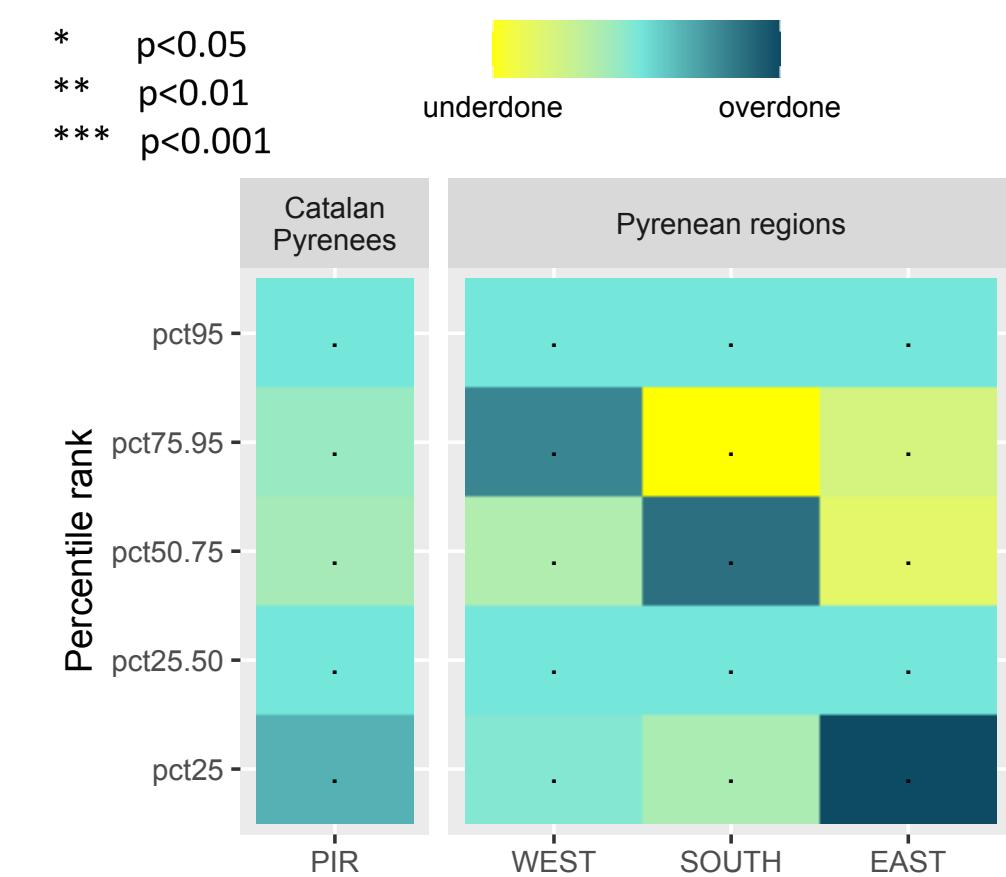

**D Pairwise T-test of PRS among regions**



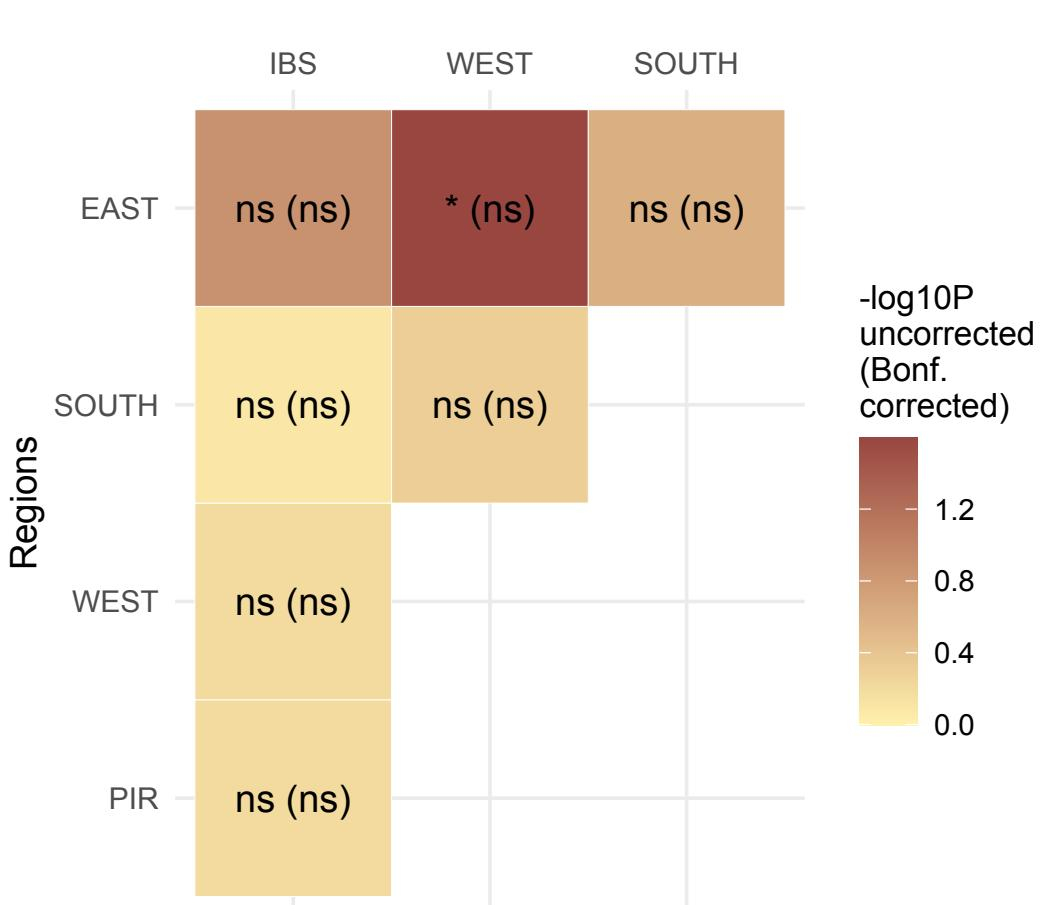

**E Cumulative Density Function**



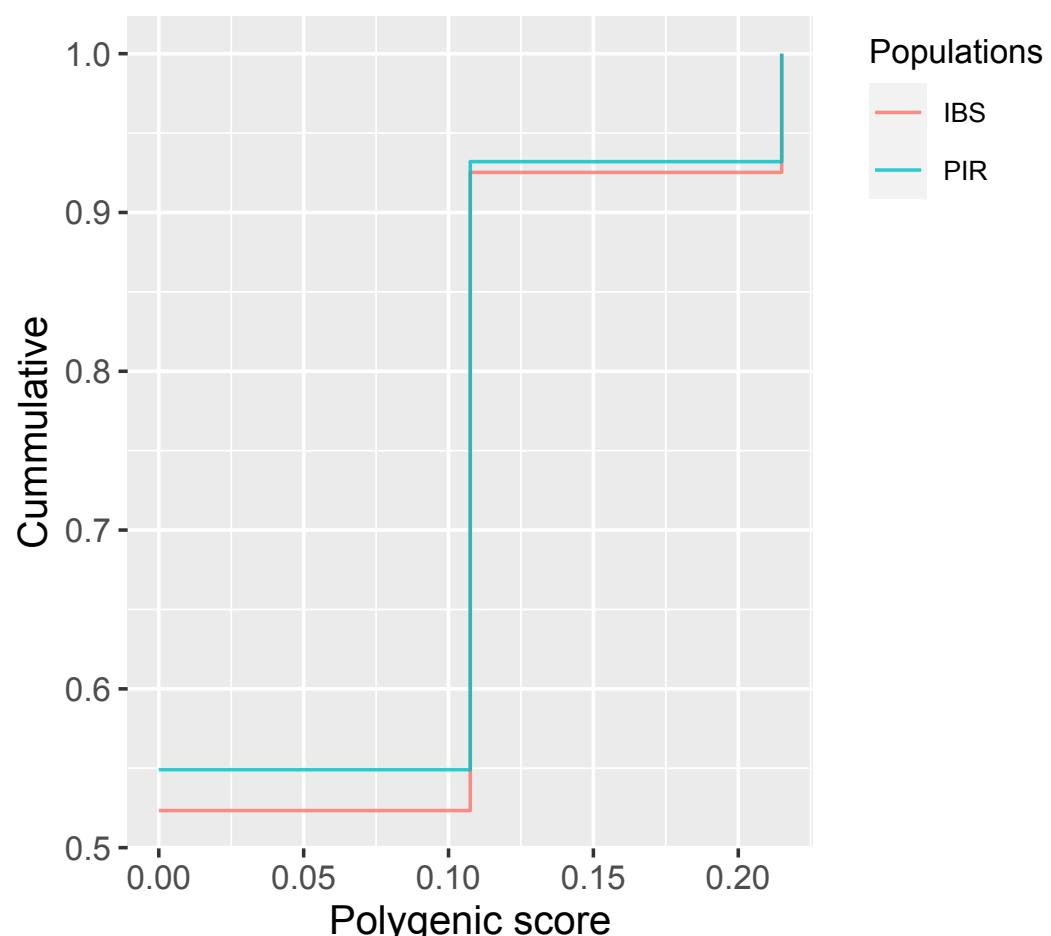

**F**

